Scholars Journal of Medical Case Reports (SJMCR)

Abbreviated Key Title: Sch. J. Med. Case Rep. ©Scholars Academic and Scientific Publishers (SAS Publishers) A United of Scholars Academic and Scientific Society, India ISSN 2347-6559 (Online) ISSN 2347-9507 (Print)

The Traumatic Vacuum Phenomenon at the Anterior Portion of the Spine: A Clue to Extensive Spinal Fracture

Youichi Yanagawa^{*} MD. PhD., Nobuhiko Hasegawa MD., Rhosuke Takahashi MD., Ikuto Takeuchi MD., Akira Itoi MD

Department of Acute Critical Care Medicine, Shizuoka Hospital, Juntendo University, Japan

	T T
	Abstract: A sixty-seven-year-old man complained back pain after falling from a
*Corresponding author	ladder. On arrival, he had no neurological deficits in either leg. Emergency truncal
Youichi Yanagawa	computed tomography (CT) demonstrated multiple rib fractures with lung
	contusion and air density at the anterior portion of the 12th thoracic spine with
Article History	fracture of the spinous process. Magnetic resonance imaging demonstrated an area
Received: 13.02.2018	of high intensity at the anterior portion of the 10 and 11th thoracic spine with the
Accepted: 19.02.2018	posterior portion of the 11 and 12th thoracic spine, suggesting extensive unstable
Published:28.02.2018	lower thoracic fracture. The present case suggested that air density at the anterior
	portion of the spine on the CT might be an important clue that suggests the
DOI:	existence of rare extensive thoracic spinal fracture.
10.36347/sjmcr.2018.v06i02.014	Keywords: Vacuum phenomenon; extensive spinal fracture; computed
	tomography; diagnosis.
Tel 442 (el 1	
	INTRODUCTION
	The presence of incidental air density at joints or fracture sites is referred
6.976223	to as the vacuum phenomenon (VP) [1]. The following mechanism is reported to
10123744	underlie the formation of the VP. If an enclosed space is allowed to expand, the

volume, the pressure within the space will fall.

The solubility of the gas in the enclosed space will decrease as the pressure of the space decreases. Decreased solubility allows the gas to leave the solution. The combination of lower nitrogen solubility and the minimal metabolism of nitrogen by the body mainly accounts for the formation of the VP. The VP is observed at locations that experience a traumatic impact; thus, an analysis of the VP may be useful for elucidating the mechanism of injuries [2]. In the case of spinal trauma, the observation of the VP near the site of the avulsion of a nerve root or pneumorrhachis is observed on computed tomography (CT) [3,4]. We herein report a case of traumatic VP at the anterior portion of the spine in a patient with extensive spinal fracture.

回流带

CASE REPORT

volume within the enclosed space will increase. In the setting of an expanding

A sixty-seven-year-old man complained back pain after falling from a ladder. His past history hypertension and benign included prostatic hypertrophy. On arrival, he was alert and his vital signs were stable, with the exception of hypertension. He had no neurological deficits in either leg. Emergency truncal CT demonstrated multiple rib fractures with lung contusion and air density at the anterior portion of the 12th thoracic spine with fracture of the spinous process (Figure 1). Magnetic resonance imaging, which was performed immediately after CT, demonstrated an area of high intensity at the anterior portion of the 10 and 11th thoracic spine with the posterior portion of the 11 and 12th thoracic spine, suggesting extensive unstable lower thoracic fracture. His trunk was stabilized in a 30degree flexural position on a bed and surgical immobilization was performed on the 4th hospital day. His postoperative course was uneventful.

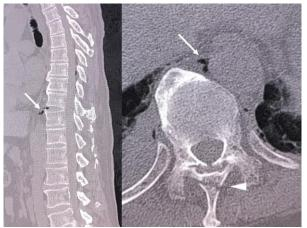

Fig-1: Computed tomography (CT) on arrival CT demonstrates air density at the anterior portion of the 12th thoracic spine (arrow) with fracture of the spinous process (triangle). Left, sagittal view; Right, axial view

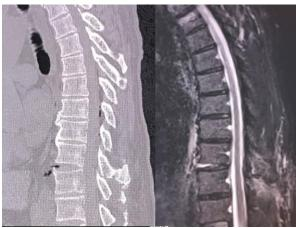

Fig-2: Computed tomography (CT) and magnetic resonance image (MRI) on arrival MRI demonstrates an area of high intensity in the anterior portion of the 10 and 11th thoracic spine with the posterior portion of the 11 and 12th thoracic spine. Left, sagittal CT view; Right, sagittal MRI view

DISCUSSION

This is the first case report to demonstrate traumatic VP at the anterior portion of spine in a patient with extensive thoracic spinal fracture.

Injury of the anterior longitudinal ligament or fracture in cases of diffuse idiopathic skeletal hyperostosis often complicate the treatment of extensive spinal fracture [5]. In such cases, the existence of hematoma at the anterior portion might suggest the possibility of extensive spinal fracture. Like the present case, the air density at the anterior portion of spine on the CT might suggest extensive thoracic spinal fracture because the extensive energy results in the expansion of the tissue and this action can lead to the formation the VP. Hyperextension injuries of the thoracolumbar spine are rare, but injuries of this type are unstable and often require surgical immobilization [6-8]. In addition, it is difficult to identify without MRI. Accordingly, the air density at the anterior portion of the spine on plain CT might be an important clue to suggest the existence of extensive thoracic spinal fracture.

CONCLUSION

The present case suggested that air density at the anterior portion of the spine on the CT might be an important clue that suggests the existence of extensive thoracic spinal fracture.

REFERENCES

- Yanagawa Y, Ohsaka H, Jitsuiki K, Yoshizawa T, Takeuchi I, Omori K, Oode Y, Ishikawa K. Vacuum phenomenon. Emergency radiology. 2016 Aug 1;23(4):377-82.
- Omori K, Ishikawa K, Obinata M, Mishima K, Fukusato S, Ohsaka H, Oode Y, Yanagawa Y. Significance of the vacuum phenomenon in patients with trauma evaluated by whole-body computed tomography. The American journal of emergency medicine. 2015 Feb 1;33(2):282-5.
- Ohsaka H, Hayashi C, Omori K, Yanagawa Y. A case of traumatic vacuum phenomenon in the sleeve of a nerve root due to nerve root avulsions. Journal of emergencies, trauma, and shock. 2017 Oct;10(4):216.
- 4. Obinata M, Omori K, Ishikawa K, Osaka H, Oode Y, Yanagawa Y. Significance of pneumorrhachis

detected by single-pass whole-body computed tomography in patients with trauma. Journal of emergencies, trauma, and shock. 2015;8(2):120-1.

- Matějka J, Skála-Rosenbaum J, Krbec M, Zeman J, Matějka T, Zeman P. Type AO/ASIF B3 fractures of the thoracic and lumbar spine. Acta chirurgiae orthopaedicae et traumatologiae Cechoslovaca. 2013;80(5):335-40.
- 6. Matejka J. Hyperextension injuries of the thoracolumbar spine. Zentralblatt fur Chirurgie. 2006 Feb;131(1):75-9.
- Yamamoto T, Kobayashi Y, Ogura Y, Takahashi Y, Shinozaki Y, Ogawa J. Delayed leg paraplegia associated with hyperextension injury in patients with diffuse idiopathic skeletal hyperostosis (DISH): case report and review of the literature. Journal of surgical case reports. 2017 Mar 1;2017(3).
- Rustagi T, Drazin D, Oner C, York J, Schroeder GD, Vaccaro AR, Oskouian RJ, Chapman JR. Fractures in Spinal Ankylosing Disorders: A Narrative Review of Disease and Injury Types, Treatment Techniques, and Outcomes. Journal of orthopaedic trauma. 2017 Sep 1;31:S57-74.