# Scholars Journal of Medical Case Reports (SJMCR)

Abbreviated Key Title: Sch. J. Med. Case Rep. ©Scholars Academic and Scientific Publishers (SAS Publishers) A United of Scholars Academic and Scientific Society, India ISSN 2347-6559 (Online) ISSN 2347-9507 (Print)

## Post-Traumatic Osteochondromatosis of the Elbow about a Case

A. Lagdid\*, O. Ben Hazim, M. Boufettal, R.A Bassir, M. Kharmaz, M.O Lamrani, M. Ouadghiri, A. Bardouni, M.M Ahfoud, M.S Berrada

\*Department of Orthopedic Surgery and Traumatology, Ibn Sina UHC, Mohamed V University, Rabat, Morocco

	<b>Abstract:</b> Our study reports a case of a post-traumatic osteochondromatosis of the
*Corresponding author	elbow. The surgical procedure took as an approach the internal way and allowed to
Dr LAGDID Abdelkrim	remove the large ossified mass and release the elbow. Rehabilitation sessions were
	undertaken postoperatively. On postoperative return of 6 months, the result was
Article History	excellent, the elbow having found complete mobility with no recurrence.
Received: 15.05.2018	Osteochondromatosis corresponds to ossification of the nodules of synovial
Accepted: 26.05.2018	chondromatosis, it is a rare affection, which affects especially the man between 20
Published: 30.05.2018	and 50 years, it is a monoarticular affection. Some authors believe that partial
	synovectomy associated with excision prevents recurrence, sarcomatous
DOI:	degeneration is possible, and is reported mainly in the knee.
10.36347/sjmcr.2018.v06i05.022	Keywords: osteochondromatosis, ossification, surgical procedure
(m) # 242 (m)	INTRODUCTION
토막했다면	Synovial chondromatosis is a metaplasia of synovial tissue characterized by

Synovial chondromatosis is a metaplasia of synovial tissue characterized by the production of cartilaginous intra-articular nodules; when these nodules ossify, we speak of osteochondromatosis. It is a relatively rare affection; the most affected joints are the knee, the hip and also the elbow. We report a case of post-traumatic osteochondromatosis of the elbow in a 36-year-old man.

### CASE REPORT

This is a 36-year-old man with a history of a fall with a point of impact in his left elbow 3 years ago, with no initial consequences.

The patient presents with a left elbow swollen, stiff with a 90 degree flessum, and intermittent pains. The X-ray of the elbow made in front and in profile, do not show vicious cal, but show a large ossified mass developed behind the humeral pallet and peri-articular (fig1a-b). This mass is better visualized by a T.D.M of the left elbow which shows a calcified cartilaginous mass engulfing the left elbow joint without a clearly visible image of exostosis (Fig 2 a-b).

The surgical procedures took as an approach the internal way and allowed the exeresis of the large ossified mass and release the elbow (fig 3a-b). Rehabilitation sessions were undertaken postoperatively. On postoperative return of 6 months, the result was excellent, the elbow having found mobility complete with no recurrence. Anatomopathological examination of the surgical piece confirmed the diagnosis of synovial osteochondromatosis by the presence of lobulated hyaline cartilage fragment with ossification foci, there was no evidence of sarcomatous degeneration.

A. Lagdid et al., Sch. J. Med. Case Rep., May 2018; 6(5): 365-367

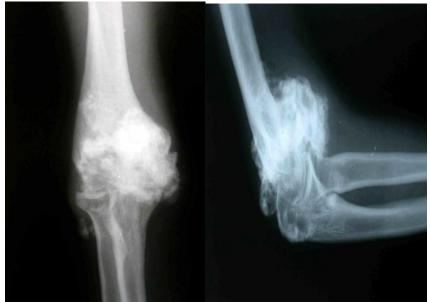

Fig-1 (a-b): X-ray of Face and profil of the elbow\_shows a large ossified mass developed behind the humeral pallet and periarticular

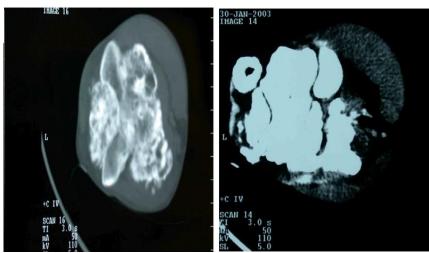

Fig-2 (a-b): T.D.M of the left elbow which shows a calcified cartilaginous mass engulfing the left elbow joint

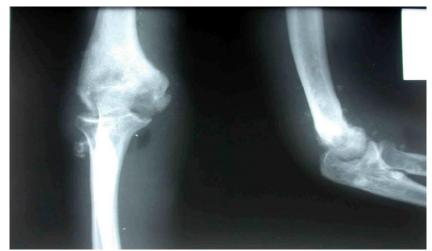

Fig-3 (a-b): Postoperative X-rays of Face and profil of the elbow showing the exeresis of the ossified mass

Available Online: https://saspublishers.com/journal/sjmcr/home

### DISCUSSION

Osteochondromatosis corresponds to ossification of the nodules of synovial chondromatosis [1-3], it is a rare affection, which affects especially the man between 20 and 50 years [1,3,4], it is is a monoarticular affection, the elbow represents a usual localization after the knee [2,4,5,6]. We distinguish the primitive form 10% [1,3,5,6], and the secondary forms (osteoarthritis, osteochondritis, trauma ...). The traumatic antecedent is very rarely found. The etiology of this affection remains uncertain, most authors speak of metaplasia of the synovial tissue [1,7], the clinical forms are numerous, we can quote the pseudotumoral form [1,4,8] as it is is the case of our patient.

The confirmation diagnosis is the anatomopathological study of the surgical piece [1,2,8,9,10]. Some authors believe that partial synovectomy associated with excision prevents recurrence [3,8,10], sarcomatous degeneration is possible, and is reported mainly in the knee [1,10].

#### CONCLUSION

Post-traumatic osteochondrastosis of the elbow is a rare affection whose diagnosis must be documented histologically, and early management avoids the advanced forms that can cause sarcomatous degeneration.

#### REFERENCES

- 1. Palazzo E, Chazerain P, Grossin M. tumeurs et dystrophie de la synoviale.Encycl Méd Chir (Eisevier,Paris). Appareil locomoteur. 1996 ; 14-140-A-10., 8 p.
- 2. Milgram JW. Synovial osteochondromatosis: a histopathological study of thirty cases. The Journal of bone and joint surgery. American volume. 1977 Sep;59(6):792-801.
- Christensen JH, Poulsen JO. Synovial chondromatosis. Acta Orthopaedica Scandinavica. 1975 Jan 1;46(6):919-25.
- Burnstein MI, Fisher DR, Yandow DR, Hafez GR, De Smet AA. Case report 502. Skeletal radiology. 1988 Sep 1;17(6):458-61.
- Jeffreys TE. Synovial chondromatosis. The Journal of bone and joint surgery. British volume. 1967 Aug;49(3):530-4.
- 6. Lesquesne M. l'ostéochondromatose synoviale. Rhumatologie. 1971 ; 23 : 69-78.
- Trifaud A, Jouglard JP, Payan H. Les phénoménes métaplasiques de l'ostéochondromatose synoviale. Rev. Chir. Orthop, 1961, 47-50.
- 8. Lyons AR, Porter KM. Chondromatose synoviale post-traumatique du coude chez un enfant de 8 ans.

Revue de chirurgie orthopédique et réparatrice de l'appareil moteur. 1993;79(2):124-6.

- Roulot E, Le Viet D. Chondromatoses synoviales primitives de la main. Rev Rhum. 1999;65:293-304.
- Anract P, Katabi M, Forest M, Benoit J, Witvoet J, Tomeno B. Chondromatose synoviale et chondrosarcome. Etude des rapports entre les deux affections. Rev Chir Orthop. 1996;82:216-3.