Scholars Journal of Medical Case Reports (SJMCR)

Abbreviated Key Title: Sch. J. Med. Case Rep.

©Scholars Academic and Scientific Publishers (SAS Publishers)

A United of Scholars Academic and Scientific Society, India

ISSN 2347-6559 (Online) ISSN 2347-9507 (Print)

Unusual Presentation of A Frontal Arteriovenous Malformation

Lamia Benantar^{1*}, Kamal Chtira¹, Houssaine Ghannane², Mohamed Yassir El Alami³, Soumaya Alj³, Said Ait Ben Ali², Khalid Aniba¹

¹Neurosurgery department A, Ibn Tofail Hospital, Mohammed VI University Hospital Center, Marrakech

$* Corresponding \ author \\$

Lamia Benantar

Article History

Received: 03.08.2018 Accepted: 14.08.2018 Published: 30.09.2018

DOI:

10.36347/sjmcr.2018.v06i09.018



Abstract: The intracranial hypertension (ICH) is an unusual consequence of the unruptured arteriovenous malformation (AVM), only 13 cases are described in the literature. We report in this observation a case of unruptured AVM revealed by a spontaneous cerebrospinal fluid (CSF) rhinorrhea due ICH. It is about a 46-year-old patient, presenting a rhinorrhea installed in a progressive way for 2 years associated to occipital headaches. The MRI objectified a wide CSF leakage of the sphenoïdal sinus associated with a voluminous frontal AVM. The arteriography confirmed the diagnosis. The initial therapeutic decision consisted of a ventriculo-peritoneale drainage, and a supervision of the AVM. The evolution was marked by the obstinacy of the rhinorrhea, and the surgical management of the AVM was decided. After the surgery, the patient reports the regression of the rhinorrhea and headache. In the literature, the ICH sees itself at young patient with broadband AVM with deep sinus drainage. The mechanism is unknown, it's not resolved by medical treatment, and the treatment of the AVM by surgery, radiosurgery or embolisation remains the treatment of choice.

Keywords: intracranial hypertension (ICH), arteriovenous malformation, arteriography.

INTRODUCTION

Spontaneous rhinorrhea is an unusual consequence of unruptured arteriovenous malformation (AVM), the rhinorrhea can be the consequence of insidious evolution of intra-cranial hypertension (ICH) caused by the AVM. Only 13 cases are described in the literature of unruptured AVM revealed by ICH syndrome [1]. We report in this observation a case of spontaneous rhinorrhée revealing an unruptured AVM.

OBSERVATION

It is about à 46-year-old patient, presenting a rhinorrhea installed in a progressive way for 2 years associated to occipital headaches. He has no medical history of craniofaciale trauma.

Clinical examination did not find any fever or meningeal syndrome. The MRI objectified a wide CSF leakage of the sphenoïdal sinus with meningeal and temporal parenchyme herniation in the sinus (figure 1) associated with a voluminous frontal AVM (figure 2).

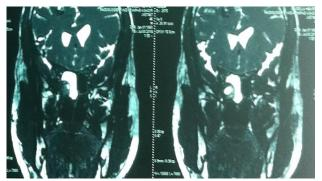

Fig-1: Coronale T2 section of brain MRI showing a CSF leakage in the side wall of the right sphenoidal sinus

²Neurosurgery department B, Arrazi Hospital, Mohammed VI University Hospital Center, Marrakech

³Radiology department, Ibn Tofail Hospital, Mohammed VI University Hospital Center, Marrakech

Fig-2: Axial T1 section of brain MRI with (left) and without (right) contrast objetifying a large frontale AVM

The arteriography confirmed the diagnosis, the nidus measures 40*25 mm, fed by several superficial branches of the sylvian artery, its drainage is assured by

two big veins which throws itself into the superior sagital sinus (SSS) and the internal cerbral vein then galien vein and rectus sinus (RS) (figure 3).

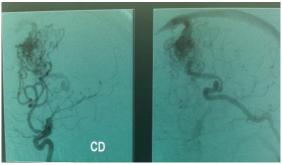

Fig-3: Cerebral arteriography objectifying a large frontal AVM fed by branches of the Sylvian artery and double drainage to the SSS and the RS

The initial therapeutic decision consisted of a ventriculo-peritoneale drainage, and a supervision of the AVM. The evolution was marked by the obstinacy of the rhinorrhea, and the surgical management of the AVM was decided. After the surgery, the patient reports the regression of the rhinorrhea and headache.

DISCUSSION

Arteriovenous malformation (AVM) is a vascular anomaly made up of direct connections between the cerebral arterial system and the venous system forming a parenchymal vascular network [2-3].

It is a pathology of the third decade [2-3]. The revelation mode of MAV is especially subarachnoid hemorrhage, seizures, headaches, neurological deficits and sometimes they are discovered incidentally [1-2-3].

The ICH is an unusual consequence of unruptured AVM, only 13 cases are described in the literature. the ICH sees itself at young patient with broadband AVM with deep sinus drainage [1-4], the exact mechanism is unknown, however several factors are incriminated: the increase of the cerebral blood volume, the disturbance of the absorption of the CSF and the cerebral oedema [5-6].

The ICH associeted to unruptured AVM is not resolved by medical treatment, and the treatment of the

AVM by surgery, radiosurgery or embolisation remains the treatment of choice [1-7-8].

CONCLUSION

The exact mechanism of the ICH causing rhinorrhea associated with unruptured AVM remain unknown. The management of the unruptured AVM stays a subject of controversies however the surgical treatment every time it is possible is the treatment of choice and leads to the normalization of the ICH and the resolution of these consequences (spontaneous rhinorhea, headaches and visual disorders).

Contributions of the authors

All the authors contributed to the medical care of the patient, as well as the writing this article they approved.

REFERENCES

- 1. Kamite Y, Akimithu T, Ohta K. A case of intracranial arteriovenous malformation presenting with intracranial hyperyension. No Shinkei Geka. 1994;22(5):485-9
- Young AM, Teo M, Martin SC. The diagnosis and management of brain arteriovenous malformation in single regional center.. World neurosurg. 2015 JUN 20
- 3. Yeh PS, Wu TC, Yeh CH. Acute cerebellar venous edema associated with unruptured cerebral

- arteriovenous malformation. Clinical Neurology and Neurosugery. 2013; 115:1123-1125
- Chimowitz MI, Little JR, Sila CA. Intracranial hypertension associated with unruptred cerebral arteriovenous malformations. Ann neurol. 1990 May;27(5):474-9
- 5. Rosenfeld JV, Widaa HA, Adams C. Neurol Med Chir. Cerebral arteriovenous malformation causing benign intracranial hypertension. 1991;31:523-525
- 6. Rossitti S. Pathophysiology of increased cerebrospinal fluid pressure associated to brain arteriovenous malformations: the hydraulic

- hypothesis. Surgical neurology international. 2013;4.
- 7. Bervini D, Morgan MK, Ritson EA, Heller G. Surgery for unruptured arteriovenous malformations of the brain is better than conservative management for selected cases: a prospective cohort study. Journal of neurosurgery. 2014 Oct;121(4):878-90.
- 8. Rosenkraz M, Regelsberger J, Zeumer H, Gryska U. Management of cerebral arterioveinous malformations associated with symptomatic congestive intracranial hypertension. Eur Neurol. 2008;59(1-2):62-6.

678