Scholars Journal of Medical Case Reports

Abbreviated Key Title: Sch J Med Case Rep ISSN 2347-9507 (Print) | ISSN 2347-6559 (Online) Journal homepage: https://saspublishers.com/journal/sjmcr/home

A Rare and Unusual Association between Serous Retinal Detachment and Acute Zonal Occult Outer Retinopathy in a Puerperal Woman

Shinji Makino*

Department of Ophthalmology, Jichi Medical University, Shimotsuke, Tochigi 329-0498, Japan

*Corresponding author: Shinji Makino DOI: 10.36347/sjmcr.2019.v07i01.013

 $\mid \textbf{Received:} \ 05.01.2019 \mid \textbf{Accepted:} \ 16.01.2019 \mid \textbf{Published:} \ 23.01.2019$

Abstract Case Report

We present a case of serous retinal detachment (SRD) and acute zonal occult outer retinopathy (AZOOR) in a 25-year-old postpartum woman with preeclampsia. She complained of visual disturbance on day 1 post-partum. Fundus examination revealed SRD in both eyes. Optical coherence tomography showed attenuation of the photoreceptor inner segment/outer segment line in both eyes. The coexistence of SRD and AZOOR in a puerperal woman is extremely rare. This present case highlights the importance for clinicians to be aware of the diagnosis of concomitant SRD and AZOOR.

Keywords: pregnancy, preeclampsia, serous retinal detachment, acute zonal occult outer retinopathy, optical coherence tomography.

Copyright @ 2019: This is an open-access article distributed under the terms of the Creative Commons Attribution license which permits unrestricted use, distribution, and reproduction in any medium for non-commercial use (NonCommercial, or CC-BY-NC) provided the original author and source are credited.

Introduction

Serous retinal detachment (SRD) is sometimes caused by hypertensive disorders in pregnancy and its associated conditions, in which the predominant eye symptoms are blurred vision, distorted vision, and reduced visual acuity [1-10]. Acute zonal occult outer retinopathy (AZOOR) is characterized by an acute zonal loss of outer retinal function involving one or both eyes. AZOOR occurs predominantly in young women. Initially, minimal or no fundus changes occur, enlarged blind spots, abnormalities electroretinograms (ERG) and permanent visual field loss often occur in this slowly progressing form of retinal pigment epithelium degeneration [11-14]. Optical coherence tomography (OCT) images from eyes with AZOOR show a loss or irregularity of the photoreceptor inner segment/outer segment (IS/OS) line in areas corresponding to reduced multifocal ERG responses and visual field defects [11-14]. Herein, we report a case of SRD and AZOOR in a 25-year-old postpartum woman.

CASE REPORT

A 25-year-old pregnant woman was transferred to previous hospital. At admission to this institute, she was alert, with a blood pressure of 166/118 mmHg and proteinuria (spot urine dipstick [4+]). On diagnosing

this condition as preeclampsia, she was immediately performed cesarean section. On day 1 post-partum, she complained of distorted vision. On ophthalmic examination, best corrected visual acuity (BCVA) was 0.1 and 0.15 in right and left eyes, respectively. Fundus examination revealed numerous white spots in deeper retinal layer and SRD around the disc and posterior fundus in both eyes. Optical coherence tomography (OCT) confirmed marked SRD in both eyes. Fluorescein angiography revealed multiple points of hyperfluorescence with dye leakage into the subretinal space. The findings of numerous white spots in deeper retinal layer were suggestive of hypertensive choroidopathy. Although the patient's blood pressure gradually began to decline once she started taking the medications, with her SRD also gradually resolving, her BCVA was not improved. Furthermore, an absent photoreceptor inner segment/outer segment (IS/OS) line was detected examined by OCT in both eyes.

She was referred to our hospital due to persistent visual disturbance. At her initial examination, BCVA was 0.07 and 0.1 in right and left eyes, respectively. Fundus examination revealed discoloration around the disc and posterior fundus in both eyes.

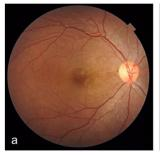

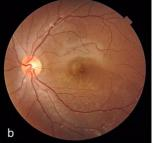

Fig-1: Fundus photographs of the (a) right and (b) left eyes

Note discoloration around the disc and posterior fundus in both eyes. On OCT revealed there

was no recovery of the IS/OS discontinuation at the foveal area.

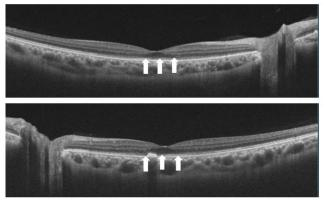

Fig-2: Optical coherence tomography images of the (a) right and (b) left eyes

OCT show an absent photoreceptor inner segment/outer segment line in both eyes (arrows). Based on these previous history and OCT findings, a diagnosis of the coexistence of SRD and AZOOR was considered. After 4 weeks, BCVA improved to 0.3 in both eyes. Fluorescein angiography and multifocal ERG were not available in this case.

DISCUSSION

This case report provides details on a female patient with preeclampsia who developed bilateral SRD and AZOOR.

Parks et al. [8] evaluated clinical features of patients with retinal and choroidal diseases presenting with acute visual disturbance during pregnancy. According to their report, acute visual loss occurred in 147 patients; 49 (38.9%) were classified into the retinal and choroidal group. The diagnoses included central chorioretinopathy (22.4%), hypertensive retinopathy with or without pre-eclampsia (22.4%), and retinal tear with or without retinal detachment (18.4%), diabetic retinopathy progression (10.2%), Vogt-Koyanagi-Harada disease (4.1%), retinal artery occlusion (4.1%), multiple evanescent white dot syndromes (4.1%), and others (14.3%). Others include the following: retinal artery occlusion, punctate inner choroidopathy with choroidal neovascularization, activation of previous tuberculosis granuloma, acute

zonal occult outer retinopathy, and central retinal vein occlusion, idiopathic choroidal neovascular membrane with choroiditis, macular subretinal hemorrhage, and retinoschisis. Therefore, the coexistence of SRD and AZOOR in a puerperal woman is extremely rare. To our best knowledge, this is the first report describing a post-partum woman with SRD and AZOOR.

Conclusions

This present case highlights the importance for clinicians to be aware of the diagnosis of concomitant SRD and AZOOR. When a pregnant woman visits for acute visual loss, the clinicians should evaluate the patient with suspicion of retinal and choroidal diseases.

Disclosure

The authors have no conflicts of interest to disclose.

REFERENCES

- Sathish S, Arnold JJ. Bilateral choroidal ischaemia and serous retinal detachment in pre-eclampsia. Clin Experiment Ophthalmol. 2000; 28: 387–390.
- 2. Tranos PG, Wickremasinghe SS, Hundal KS, Foster PJ, Jagger J. Bilateral serous retinal detachment as a complication of HELLP syndrome. Eye (Lond). 2002; 16: 491–492.
- Mayer WJ, Hakim I, Ulbig MW, Kernt M, Haritoglou C. Non-mydriatic wide field fundus

- photography in bilateral serous retinal detachment due to HELLP syndrome. Arch Gynecol Obstet. 2012; 286: 819-820.
- Gogia V, Sharma S, Deka D, Dadhwal V, Venkatesh P. Bilateral retinal detachment: A clue to diagnosis of HELLP syndrome. Can J Ophthalmol. 2014; 49: e5–8.
- 5. Morisawa H, Makino S, Takahashi H, Sorita M, Matsubara S. Retinal detachment in hemolysis, elevated liver enzymes, and low platelet count (HELLP) syndrome: Color vision abnormality as the first and predominant manifestation. J Obstet Gynaecol Res. 2015; 41: 1835-1838.
- 6. Errera MH, Kohly RP, da Cruz L. Pregnancy-associated retinal diseases and their management. Surv Ophthalmol. 2013; 58: 127-142.
- 7. Aoyagi R, Hayashi T, Tsuneoka H. Choroidal thickening and macular serous retinal detachment in pregnancy-induced hypertension. Int Med Case Rep J. 2015; 8: 291-294.
- 8. Park YJ, Park KH, Woo SJ. Clinical features of pregnancy-associated retinal and choroidal diseases causing acute visual disturbance. Korean J Ophthalmol. 2017; 31: 320-327.
- 9. Sato T, Takeuchi M. Pregnancy-induced hypertension-related chorioretinitis resembling uveal effusion syndrome: A case report. Medicine (Baltimore). 2018; 97: e11572.
- 10. Maggio E, Polito A, Freno MC, Pertile G. Multimodal imaging findings in a case of severe central serous chorioretinopathy in an uncomplicated pregnancy. BMC Ophthalmol. 2015; 15: 183.
- 11. Monson DM, Smith JR. Acute zonal occult outer retinopathy. Surv Ophthalmol. 2011; 56: 23-35.
- 12. Gass JD, Agarwal A, Scott IU. Acute zonal occult outer retinopathy: a long-term follow-up study. Am J Ophthalmol. 2002; 134: 329–339.
- 13. Li D, Kishi S. Loss of photoreceptor outer segment in acute zonal occult outer retinopathy. Arch Ophthalmol. 2007; 125: 1194-1200.
- 14. Spaide RF, Koizumi H, Freund KB. Photoreceptor outer segment abnormalities as a cause of blind spot enlargement in acute zonal occult outer retinopathy-complex diseases. Am J Ophthalmol. 2008; 146: 111-120.