Scholars Journal of Medical Case Reports

Abbreviated Key Title: Sch J Med Case Rep ISSN 2347-9507 (Print) | ISSN 2347-6559 (Online)

Journal homepage: https://saspublishers.com/journal/sjmcr/home

Antisynthetase Syndrome with Anti-PL12 Antibodies and Cardiac Involvement

Ibtissam Romani*, Mohammed El Jamili, Rida Chniber, Mustapha El Hattaoui

Department of Cardiology, University Hospital Mohammed VI, Marrakech, Morocco

*Corresponding author: Ibtissam Romani | Received: 05.02.2019 | Accepted: 15.02.2019 | Published: 28.02.2019

DOI: 10.36347/sjmcr.2019.v07i02.014

Abstract Case Report

Background: The antisynthetase syndrome (ASS) is characterized by autoimmune myopathy, interstitial lung disease, cutaneous involvement, arthritis, fever, and antibody specificity. Clinicians should be familiar with this entity. Cardiac involvement is uncommon but possible. **Case report:** We describe anti PL12 positive patient with antisynthetase syndrome who also developed complete atrioventricular heart block, depressed biventricular function leading to congestive heart failure and pulmonary hypertension. The patient was diagnosed with ASS based on clinical manifestations, detection of serum AS antibodies, myositis confirmation and presence of diffuse interstitial lung involvement. She was treated with diuretic and corticosteroid therapy. Permanent pacemaker implantation was performed with no complication. On the follow up, the patient responded well to steroids and cyclophosphamide pulse. **Conclusion:** Antisynthetase syndrome is a rare entity with morbidity and mortality typically attributed to myositis and lung involvement. This is the first report of ASS associated complete heart block, cardiomyopathy and pulmonary hypertension. Given the potentially fatal consequences, the cardiac involvement should be considered in patients with antisynthetase syndrome.

Keywords: Antisynthetase syndrome; complete heart block; cardiomyopathy; heart failure; pulmonary hypertension. **Abbreviations:** ASS = antisynthetase syndrome; AV block= atrioventricular block; interstitial lung disease=ILD.

Copyright @ 2019: This is an open-access article distributed under the terms of the Creative Commons Attribution license which permits unrestricted use, distribution, and reproduction in any medium for non-commercial use (NonCommercial, or CC-BY-NC) provided the original author and source are credited.

Introduction

Antisynthetase syndrome (ASS) is a rare, chronic, autoimmune disorder of unknown etiology. It belongs to the category of autoimmune inflammatory myopathies and is characterized by the presence of various but mutually exclusive anti-tRNA synthetase autoantibodies including anti-PL-12 [1, 2]. Cardiac involvement is much less reported than in other myopathies and is associated with worse outcomes compared with cases without cardiac involvement [3-6]. Abnormalities of nearly every component of the cardiac structure have been reported, including the pericardium (pericarditis), myocardium (conduction system abnormalities, myocarditis, cardiomyopathy), and endocardium (mitral valve prolapse) [5, 6]. It includes subclinical changes or different features like congestive heart failure [7, 8]. Although, several reports have described disturbances of rhythm and conduction associated with idiopathic inflammatory myopathies, there are a very few reports in the literature presenting patients with ASS and complete or high grade atrioventricular (AV) blocks. Furthermore, ASS is not associated with cardiomyopathy and myocardial involvement in this condition is poorly described. The rare association of complete AV block, cardiomyopathy and pulmonary hypertension with ASS

and interesting course of the patient prompted us to report this case.

CASE REPORT

A 36 year old woman was admitted to the Department of Cardiology in our hospital due to generalized weakness, presyncopal episodes, and exertional dyspnea (NYHA class III).

Past medical history revealed presence of arthralgias for last 2 years involving bilateral interphalangeal and metacarpophalangeal joints, elbow and knee joints, history suggestive of Raynaud's phenomenon and weakness of limbs. She had no known allergies and family history was not significant. She did not use alcohol, tobacco, illicit substances, or supplements.

At presentation, she appeared fatigued and dyspneic after speaking a few sentences. Physical examination revealed jugular vein distension and peripheral edema. Auscultation of chest revealed basal inspiratory crepitations. Her heart rate was 40 bpm and the blood pressure was 100/55 mmHg.

In addition, she had "mechanic's hands" and marked bilateral proximal muscle weakness of the upper and lower extremities. The Electrocardiography (ECG) revealed a type 1 second-degree AV block Mobitz I.

Transthoracic echocardiography (TTE) showed severe enlargement of all 4 cardiac chambers, left ventricular end-diastolic diameter (LVEDD) of 60 cm, left ventricular ejection fraction (LVEF) of 30%–35%, marked right ventricular (RV) dysfunction, pulmonary hypertension (estimated at 70mmHg) and moderate tricuspid regurgitation, without evidence of pericardial effusion.

Laboratory studies showed elevations of serum creatine phosphokinase (CK): 1070 UI/1 (Normal < 179 UI/1) and lactate dehydrogenase (LDH): 435 UI/1 (N = 76–156), and raised CRP: 60mg/l and sedimentation rate: 80 mm/h. Anti–PL12 antibodies was positive. Antinuclear antibody and anti-DNA were negative and other biochemical parameters were normal. Chest radiograph showed interstitial syndrome (Fig. 1).CT scan of thorax revealed signs of diffuse interstitial lung disease (ILD) (Fig.2). Pulmonary function tests were not done.

Electromyography (EMG) of all 4 limbs revealed a generalized myopathic pattern. Muscle biopsy from biceps showed inflammatory myopathy consistent with polymyositis. 24-hour Holter recordings showed 2/1 AV block and some ventricular extrasystoles.

The positive titre of anti PL12 antibodies associated with myositis supported the diagnosis of ASS with an ILD and cardiac involvement: heart AV block, cardiomyopathy and pulmonary artery hypertension.

The patient was treated with diuretic therapy and IV methylprednisolone 1g pulse was started from 3rd day of admission. On 4th day of admission, patient had worsening of symptoms. She had BP of 95/60mmHg and pulse was 19/min. ECG showed a complete AV block with escape ventricular beats. Due to her clinical presentation, permanent dual chamber pacemaker implantation was performed with no complication (Fig. 3)

The patient was initiated on Cyclophosphamide pulse, which resulted in improved muscle strength and exercise tolerance during her hospital admission. She was initiated on guidelinebased heart failure management, including angiotensinconverting enzyme inhibitor (ACE-I) and aldosterone antagonist therapies; beta-blocker therapy was initiated before discharge. Patient was discharged on 20th day with no symptoms and improved muscle power and was advised to continue monthly cyclophosphamide and oral prednisolone. She was on regular follow-up with gradual tapering of the steroid. Eight months later, she presented with palpitations. ECG showed atrial flutter reduced with successful electrical cardioversion. Now, at 21 months of follow-up, the patient improved clinically, LVEF improved to of 40%-45%, and pulmonary pressure to 40 mmhg.

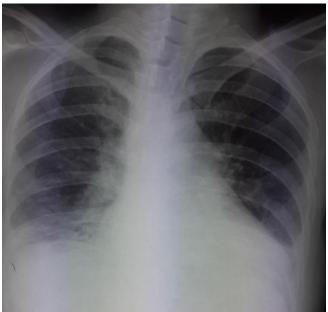

Fig-1: the chest X-ray showing interstitial syndrome

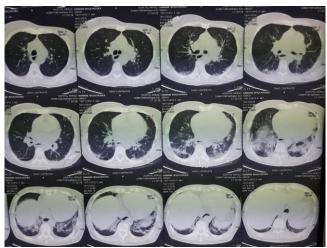

Fig-2: CT thorax showing ILD

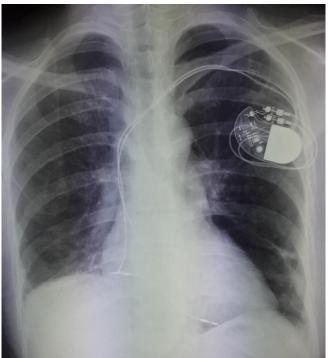

Fig-3: The chest X-ray showing the appropriate placement of the both atrial and ventricular pacemaker electrodes

DISCUSSION

The inflammatory myopathies comprise a heterogenous group of chronic autoimmune disorders of unknown etiology. Polymyositis (PM) and dermatomyositis (DM) are the two major entities which constitute this group of diseases. As other systemic autoimmune disorders, PM and DM are associated with serum autoantibodies, some of which are detected almost exclusively in these diseases. Several of these autoantibodies are related to particular clinical manifestations, marking, therefore, important clinical subgroups [9].

A major subgroup in inflammatory muscle disease is the ASS characterized by the presence of anti-synthetase antibodies. The presence of AS

antibodies along with a distinctive clinical phenotype characterized by inflammatory myopathy, non-erosive arthritis, ILD, fever, and fissured, hyperkeratotic skin changes on the lateral and palmar surface of the hands and fingers ("mechanic's hands") constitutes the ASS [10–14]. In patients with AS syndrome, significant morbidity and mortality is attributed to ILD, and the presence of ASS antibodies is the strongest predictor for the development of ILD [14, 15].

Different anti-ARS specificities have been described, anti-Jo1 antibodies being the most common. The other antibody specificities, including anti-alanyl (PL12) are less commonly found.

Clinically manifest cardiac involvement in PM and DM is relatively rare. In contrast, subclinical manifestations are frequently reported and are predominated by conduction abnormalities and arrhythmias detected by ECG [16].

Cardiovascular manifestations are much less reported in AS syndrome than in other myopathies and are associated with worse outcomes compared with cases without cardiac involvement [3].

Abnormalities of nearly every component of the cardiac structure, including the pericardium (pericarditis), myocardium (conduction system abnormalities, myocarditis, cardiomyopathy, congestive heart failure) have been reported in PM/DM cases, but exact prevalence in ASS is unknown [16,17].

We present a case of typical AS syndrome with polyargtralgia, Raynaud's phenomenon, ILD and positive anti-PL12 antibody, associated with cardiac involvement represented by clinical heart failure and complete AV block. The young age of our patient, the absence of cardiac past medical history and other etiology, connect the heart block and cardiomyopathy to the AS syndrome. To our knowledge, this association of AS syndrome with 2 cardiac abnormalities in the same patient has not been described in the literature. Complete heart block fortunately occurs very rarely and has been reported in only 2 cases of AS syndrome patients so far.

Proposed mechanisms of cardiac involvement in ASS include coronary artery inflammation leading to vasculitis, intimal proliferation, microvascular disease, or coronary vasospasm, all of which may contribute to impaired LV function and conduction abnormalities [18, 19]. It is also probable that underlying autoimmune processes may contribute to myocarditis owing to its effects on humoral and cellular immune mechanisms [20].

Cardiac involvement in inflammatory myopathies is polymorphic. The most frequently reported clinically overt manifestations are congestive heart failure, cardiomyopathy, right heart failure, myocarditis, pulmonary hypertension (PH) and conduction abnormalities [21-24]. Pericardial effusion also reported in one case [25]. Myocarditis can indeed lead to the development of dilated cardiomyopathy in 30% of cases. In inflammatory myositis and in ASS in particular, the occurrence of PH has never been systematically evaluated and its description rests only upon isolated case reports [26, 27]. PH comprises many causes, including pulmonary arterial hypertension (PAH), left heart disease, chronic lung diseases and others. Overt cardiac manifestations may be apparent at time of myositis diagnosis but may also develop and become manifest after the treatment has been initiated. Cardiac failure usually occurs together with active

skeletal muscle involvement, but it may also develop despite low inflammatory activity in skeletal muscle disease, during immunosuppressive treatment or even when in remission.

As expected, there are no guidelines to aid in the diagnosis of cardiac manifestations associated with ASS. ECG is a reasonable initial test to screen for cardiac involvement. Echocardiography is helpful for the detection of cardiomyopathy and PH. However, gadolinium-enhanced cardiac MRI is more useful for the diagnosis of myocarditis, because it can show areas of delayed enhancement, consistent with an inflammatory process [28].

Corticosteroid therapy remains the first line of treatment for ASS, although there are no controlled studies of this therapy [29]. Steroid-sparing immunosuppressant agents, including azathioprine, mycophenolate mofetil, cyclosporine, and tacrolimus can be used; however, only case reports are available on the use of these treatments for ASS, and their effects on ASS-associated cardiac involvement are unknown[29].

Medical therapy does not necessarily prevent cardiac complications, such as complete heart block or fatal arrhythmias, which have occurred in patients receiving treatment with steroids or steroid-sparing agents [30–32]. The effects of corticosteroid treatment and other immunosuppressive on cardiac manifestations are conflicting. In some cases, congestive heart failure improved during corticosteroid treatment progressed in other individuals [33, 34]. The conductive disorders are generally unresponsive to corticosteroids [32]. Most authors agree on the need for pacemaker implantation in symptomatic conduction disorders as is the case of our patient [1-4]. In the autopsy study by Denbow et al. [35], the occurrence of myocarditis appeared to be independent of steroid therapy [34]. Besides the immunosuppressive therapy, patients with congestive heart failure have been treated with traditional heart medication. Recently there was one report of successful heart transplant for dilated cardiomyopathy in a woman with polymyositis, with a 14-month post-operative observation period [36].

Conclusion

In conclusion, this case report emphasizes that cardiac involvement in ASS in particular complete heart block, pulmonary hypertension, cardiomyopathy and resultant congestive heart failure is possible and may have very serious clinical implications. Based on this observation, we suggest that ASS should be considered with idiopathic patients presenting an cardiomyopathy, conduction abnormalities inflammatory myopathy. Finally, further investigation is needed to elucidate the pathophysiologic mechanisms of ASS to improve diagnostic and therapeutic strategies.

REFERENCES

- Marguerie C, Bunn CC, Beynon HL, Bernstein RM, Hughes JM, So AK, Walport MJ. Polymyositis, pulmonary fibrosis and autoantibodies to aminoacyl-tRNA synthetase enzymes. QJM: An International Journal of Medicine. 1990 Oct 1;77(1):1019-38.
- Hervier B, Devilliers H, Stanciu R, Meyer A, Uzunhan Y, Masseau A, Dubucquoi S, Hatron PY, Musset L, Wallaert B, Nunes H. Hierarchical cluster and survival analyses of antisynthetase syndrome: phenotype and outcome are correlated with anti-tRNA synthetase antibody specificity. Autoimmunity reviews. 2012 Dec 1;12(2):210-7.
- 3. Oppenheim H. Zur dermatomyositis. Ber Klin Wochenschr. 1899; 36:805–807.
- Bazzani C, Cavazzana I, Ceribelli A, Vizzardi E, Dei Cas L, Franceschini F. Cardiological features in idiopathic inflammatory myopathies. Journal of Cardiovascular Medicine. 2010 Dec 1;11(12):906-11.
- 5. Hochberg MC, Feldman D, Stevens MB. Adult onset polymyositis/dermatomyositis: an analysis of clinical and laboratory features and survival in 76 patients with a review of the literature. InSeminars in arthritis and rheumatism 1986 Feb 1 (Vol. 15, No. 3, pp. 168-178). WB Saunders.
- Lu Z, Guo-chun W, Li M, Ning Z. Cardiac involvement in adult polymyositis or dermatomyositis: a systematic review. Clinical cardiology. 2012 Nov;35(11):685-91.
- 7. Lundberg IE. The heart in dermatomyositis and polymyositis. Rheumatology. 2006 Oct 1;45(suppl_4):iv18-21.
- 8. Van Gelder H, Charles-Schoeman C. The heart in inflammatory myopathies. Rheumatic Disease Clinics. 2014 Feb 1;40(1):1-0.
- Medsger TA, Oddis CV. Inflammatory muscle disease. Clinical features. Rheumatology. Eds JH Klippel, PA Dieppe. London, UK: Mosby. 1994.
- 10. Yoshida S, Akizuki M, Mimori T, Yamagat H, Inada S, Homma M. The precipitating antibody to an acidic nuclear protein antigen, the Jo-1, in connective tissue diseases. Arthritis & Rheumatism: Official Journal of the American College of Rheumatology. 1983 May;26(5):604-11.
- 11. Targoff IN. Autoantibodies and their significance in myositis. Current rheumatology reports. 2008 Aug 1;10(4):333-40.
- 12. Targoff IN. Laboratory testing in the diagnosis and management of idiopathic inflammatory myopathies. Rheumatic diseases clinics of North America. 2002 Nov;28(4):859-90.
- 13. Brouwer R, Hengstman GJ, Egberts WV, Ehrfeld H, Bozic B, Ghirardello A, Grøndal G, Hietarinta M, Isenberg D, Kalden JR, Lundberg I. Autoantibody profiles in the sera of European patients with myositis. Annals of the rheumatic diseases. 2001 Feb 1;60(2):116-23.
- 14. Katzap E, Barilla-LaBarca ML, Marder G.

- Antisynthetase syndrome. Current rheumatology reports. 2011 Jun 1;13(3):175.
- 15. Váncsa A, Csípő I, Németh J, Dévényi K, Gergely L, Dankó K. Characteristics of interstitial lung disease in SS-A positive/Jo-1 positive inflammatory myopathy patients. Rheumatology international. 2009 Jun 1;29(9):989-94.
- 16. Hochberg MC, Feldman D, Stevens MB. Adult onset polymyositis/dermatomyositis: an analysis of clinical and laboratory features and survival in 76 patients with a review of the literature. InSeminars in arthritis and rheumatism 1986 Feb 1 (Vol. 15, No. 3, pp. 168-178). WB Saunders.
- NilomKhound, MrinalCh. Bhattacharyya, BhaskarJyotiKakati, Anti Synthetase Syndrome – A Case Report, IOSR Journal of Dental and Medical Sciences. 2018; 2279-0861.
- Haupt HM, Hutchins GM. The heart and cardiac conduction system in polymyositisdermatomyositis: a clinicopathologic study of 16 autopsied patients. Am J Cardiol. 1982; 50:998– 1006.
- 19. Kagen LJ, editor. The inflammatory myopathies. Springer Science & Business Media; 2009 Jun 10.
- Ghirardello A, Zampieri S, Tarricone E, Iaccarino L, Bendo R, Briani C, Rondinone R, Sarzi-Puttini P, Todesco S, Doria A. Clinical implications of autoantibody screening in patients with autoimmune myositis. Autoimmunity. 2006 Jan 1;39(3):217-21.
- Poveda Gomez F, Merino JL, Mate I, Sobrino JA, Camacho J, Gamallo C. Polymyositis associated with anti-Jo1 antibodies: severe cardiac involvement as initial manifestation. Am J Med. 1993; 94:110–111.
- 22. Ketlogetswe KS, Aoki J, Traill TA, Cingolani OH. Severe aortic regurgitation secondary to antisynthetase syndrome. Circulation. 2011 Jul 19;124(3):e40-1.
- 23. Sharma, Orbai, Desai, Cingolani. Brief report: Antisynthetase Syndrome- Associated Myocarditis. J Card fail 2014 December. 20(12): 939-945
- 24. Shah, Patel. Acute Onset Anti-Synthetase Syndrome. J Clin Med Res. 2016;8(9):683-687
- Bazzani C, Cavazzana I, Ceribelli A, Vizzardi E, Dei Cas L, Franceschini F. Cardiological features in idiopathic inflammatory myopathies. J Cardiovasc Med. 2010; 11:906–911.
- Minai OA. Pulmonary hypertension in polymyositis-dermatomyositis: clinical and hemodynamic characteristics and response to vasoactive therapy. Lupus. 2009 Oct;18(11):1006-10
- 27. Chatterjee S, Farver C. Severe pulmonary hypertension in Anti–Jo-1 syndrome. Arthritis care & research. 2010 Mar;62(3):425-9.
- 28. Ohata S, Shimada T, Shimizu H, Murakami Y, Matsuno Y. Myocarditis associated with polymyositis diagnosed by gadolinium-DTPA. The Journal of rheumatology. 2002;29(4):861-2.

- Katzap E, Barilla-LaBarca ML, Marder G. Antisynthetase syndrome. Current rheumatology reports. 2011 Jun 1;13(3):175.
- 30. WHITE PG, Podgorski MR, Mcleod TI, Clarke AK. Acute myocarditis causing fatal ventricular arrhythmia in treated polymyositis. Rheumatology. 1988 Oct 1;27(5):399-402.
- 31. Allanore Y, Vignaux O, Arnaud L, Puéchal X, Pavy S, Duboc D, Legmann P, Kahan A. Effects of corticosteroids and immunosuppressors on idiopathic inflammatory myopathy related myocarditis evaluated by magnetic resonance imaging. Annals of the rheumatic diseases. 2006 Feb 1:65(2):249-52.
- 32. Younes M, Béjia I, Zrour-Hassen S, Touzi M, Haddada F, Mâatoug F, Bergaoui N. Polymyositis with antisynthetase syndrome and cardiac involvement. La Revue de medecine interne. 2005 Aug;26(8):673-5.
- 33. Oka M, Raasakka T. Cardiac involvement in polymyositis. Scandinavian journal of rheumatology. 1978 Jan 1;7(4):203-8.
- 34. Stern R, Godbold JH, Chess Q, Kagen LJ. ECG abnormalities in polymyositis. Archives of internal medicine. 1984 Nov 1;144(11):2185-9.
- 35. Denbow CE, Lie JT, Tancredi RG, Bunch TW. Cardiac involvement in polymyositis. Arthritis & Rheumatism: Official Journal of the American College of Rheumatology. 1979 Oct;22(10):1088-92.
- 36. Afzal A, Higgins RS, Philbin EF. Heart transplant for dilated cardiomyopathy associated with polymyositis. Heart. 1999 Oct 1;82(4):e4-.