Scholars Journal of Medical Case Reports

Abbreviated Key Title: Sch J Med Case Rep ISSN 2347-9507 (Print) | ISSN 2347-6559 (Online) Journal homepage: https://saspublishers.com/journal/sjmcr/home

A Rare Mitochondrial Disorder: Leigh Syndrome – A Case Report

Razan Alnafeesah, Ahmed Alwatban, Omar Abdullah, Mohammed Alnafeesah, Fahad Alsohime, Badi Alenazi*

¹Razan Alnafeesah Pediatric Resident at Alyammamh Hospital, Riyadh, Saudi Arabia

²Ahmed Alwatban Neonatology Fellow at Prince Sultan Military Hospital, Riyadh, Saudi Arabia

³Omar Abdullah Pediatric Resident at Salmaniya Hospital, Manama, Bahrain

⁴Mohammed Alnafeesah Medical Student at Prince Sattam Bin Abdulaziz University, Al Kharj, Saudi Arabia

⁵Fahad Alsohime, Consultant Pediatric Intensivest College of Medicine King Saud University, Riyadh Saudi Arabia

⁶Badi Alenazi Pediatric Endocinology Consultant at Alyammamh Hospital, Riyadh, Saudi Arabia

*Corresponding author: Dr. Badi Alenazi DOI: 10.36347/sjmcr.2019.v07i05.016 | Received: 18.05.2019 | Accepted: 25.05.2019 | Published: 30.05.2019

Abstract

Leigh syndrome (also called Leigh disease and subacute necrotizing encephalomyelopathy) is a rare inherited neurometabolic disorder that affects the central nervous system. We report a case with hypoactive with paucity of limbs movement, weak crying, poor feeding, developmental delay, decelerated head growth and abnormal eye movement described as oscillatory non rhythmic eyeball movement. Magnetic resonance imaging showing signal intensity changes bilateral in the globus balledi, thalami and the midbrain, mild Atrophic brain changes that lead to the diagnosis of Leigh syndrome.

Keywords: Mitochondrial disorder, Leigh syndrome, necrotizing encephalomyelopathy.

Copyright @ 2019: This is an open-access article distributed under the terms of the Creative Commons Attribution license which permits unrestricted use, distribution, and reproduction in any medium for non-commercial use (NonCommercial, or CC-BY-NC) provided the original author and source are credited.

INTRODUCTION

Leigh syndrome (also called Leigh disease and subacute necrotizing encephalomyelopathy) is a rare inherited neurometabolic disorder that affects the central nervous system. It is named after Archibald Denis Leigh, a British neuro-psychiatrist who first described the condition in 1951[1].

Most of the time, Leigh's disease is inherited as an autosomal recessive trait but mitochondrial inheritance and X-linked recessive are also exceptions [1]. Clinically characterized by psychomotor delay or regression, hypotonia brainstem signs, ataxia, pyramidal signs, respiratory insufficiency, lactate acidemia and acute deterioration followingcommon infections [3]. The diagnosis is usually done based on clinical features, metabolic abnormalities, mode of inheritance and particularly advanced neuroimaging techniques findings, we report a 4 months old child with clinical laboratory features of Leigh Syndrome and suggested by neuro-imaging.

CASE REPORT

Presentation

A 4-month-old up 2-months immunized girl of consanguineous mating parents Admitted into Alyammamh hospital then transferred to King Khalid University Hospital in Riyadh with the complaints of poor activity described as being of hypoactive with paucity of limbs movement, weak crying, poor feeding for 3weeks. Also there are 2 other com-plains started at 3rd month of life (not control her neck and abnormal eye movement described as oscillatory non rhythmic eyeball movement lasting for seconds then resolved spontaneously). She had a history of constipation and decrease urine output for 1 week. No past-medical history. She had no history of convulsion or trauma to the head, no honey ingestion. His perinatal period was un- eventful and the growth was normal. No history of intrauterine fetal death or abortion, no smellier condition. Developmental history (no visual fixation on objects but she used to react to sounds which was lost over last 2-3 weeks, lack of head control, no social smile, no cooing).

Examination

Findings revealed that she was looks lethargic and hypoactive with paucity of spontaneous movements of extremities. Growth parameters: weight 4.5kg 3rd%, length 53 cm. 3rd%, Head circumference at birth was 36 cm, at present was 38.4 cm. The increment over 4 months is 2.4cm. Vitals signs were normal limit. Hair was brownish in color. Ear-Nose-Throat findings were normal. BCG mark was present. On examination of the nervous system, she was not interesting in urrounding , doesn't fix on objects, having on & off horizontal nystagmus, pupils reactive to light equal, fundus could

Case Report

not be visualized due to nystagmus, no ptosis, no facial weakness. Weak crying sound but no hoarseness, reaction to sounds was not constant. Has central tongue with no fasciculation. She has normal muscle bulk and consistency, axial hypotonia.

Moving the 4 extremities against gravity with Deep Tendon Reflex +2. Weak primitive reflexes (MORO, planter grasps, other absent).

Investigations

Showed slightly raised ammonia level (49 μ mol/L). Serum lactate was increased (11 mmol/L). Blood glucose level was normal. Complete blood cell: normal Thyroid function test within normal. Urinary ketones were absent. Creatine kinase level was within normal limit. Cerebrospinal Fluid chemistry, cytology, culture unremarkable. Blood gas: PH=7.13 PCO2= 43 HCO3=12.6, Anion gap=22. IMD panel Transcranial Magnetic Stimulation (TMS) with biotinidase screening was normal. Urinary organic acid analysis showed no

specific findings. Electroencephalography unremarkable. Magnetic Resonance Imaging of brain T2/flair axial sections showing signal intensity changes bilatera in the globus balledi, thalami and the midbrain and mild atrophic brain changes (Figure 1). Magnetic Resonance Spectoscopy demonstrates a large lactate high double peak suggestive subacute necrotizing encephalopathy (Leigh disease; Figure 2). Patient deteriorated, progressive went in encephalopathy with lactic acidosis.

Treatment

Admitted to PICU connected to cardiopulmonary monitoring, full septic screening done treated with cocktail therapy biotin, thiamin, L-carnitin and Co enzyme Q10. Second day she is deteriorated: bradypnea RR: 10, HR:155. Connected to Mechanical Ventilation. With no improvement and AFTER multidisciplinary team meeting was conducted (metabolic, neurology, PICU and primary team) they decide: DNR, Labs PRN.

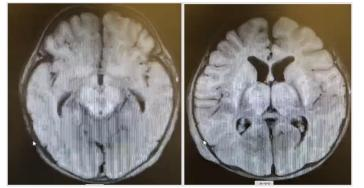

Fig-1: MR imaging of brain T2/flair axial sections showing signal intensity changes bilateral in the globus balledi, thalami and the midbrain and mild atrophic brain changes)

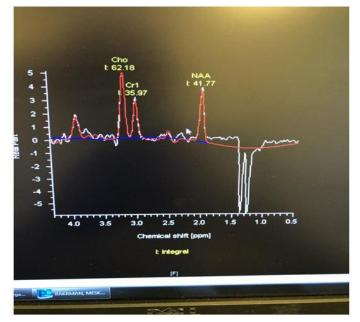

Fig-2: MR spectoscopy demonstrates a large lactate high double peak

DISCCUTION

Leigh syndrome (LS) is the most common presentation of a defined mitochondrial disease in pediatrics [2]. The estimated prevalence was affect approximately 1 per 40,000 live births [3]. The classical form develops in less than 2 years (infantile form) accounted for approximately 80 percent of cases. But others may present in childhood (juvenile form) and unusually in adulthood [5]. Affected child usually normal at birth and become symptomatic within the first year of life, progress at a rapid rate, with the earliest signs potentially being poor sucking ability and a loss of motor skills and head control [3].

The term 'Leigh syndrome' should be used in cases where the three most characteristic features of the disease are present, these being: (i) a neurodegenerative phenotype; (ii) mitochondrial dysfunction and (iii) bilateral CNS lesions is accompanied by a broad range of neurologic manifestations, including psychomotor delay/regression, strabismus, muscular hypotonia, nystagmus, swallowing difficulty, ataxia, respiratory insufficiency, pyramidal signs, acute deterioration following common infections and lactate academia[6]. Respiratory failure is usually responsible for mortality [4]. Respiratory chain enzymes defect is the responsible in Leigh disease, due to deficiency of cytochrome-cdehydrogenase oxid oxidase, pyruvate and biotinidase[1].

The differential diagnosis include perinatal asphyxia, kernicterus, carbon monoxide poisoning, methanol toxicity, thiamine deficiency, Wernicke's encephalopathy, Wilson's disease, biotin-responsive basal ganglia disease and some forms of encephalitis. In contrast to Wernicke's encephalopathy mamillary bodies are spared from pathological changes. A differentiation to Wilson's disease is possible through laboratory studies of the blood [1].

No specific therapy for mitochondrial disorders in children is available. The aim of symptomatic treatment is to improve the ATP production and to lower the lactate levels. Treatment generally involve variation of vitamin and supplement therapies, often in "cocktail" combination, and are only partially effective. Thiamine, a cofactor of pyruvate dehydrogenase has been reported to be improving the neurological status in some patients. Marked improvement was observed with riboflavin, which nearly normalized the ATP. Coenzyme Q and carnitine have also been found to be effective. Physical therapists

many times help with exercises that can assist the person to maintain strength and range of motion. As Leigh's disease progresses, an occupational therapist can provide the person with positioning devices for their comfort [1].

CONCLUSION

The diagnosis of Leigh syndrome should be considered in a child with the diagnostic criteria: (1) Progressive neurological disease with motor and intellectual developmental delay. (2) Signs and symptoms of brain-stem and/or basal ganglia disease. (3)Raised lactate levels in blood and/or cerebrospinal fluid. (4) Characteristic symmetric necrotic lesions in the basal ganglia and/or brainstem. The most characteristic neuroradiological findings are bilateral, symmetric focal hyperintensities in the basal ganglia, thalamus, substantia nigra, and brainstem nuclei. Proton spectroscopy demonstrates elevated brain lactate levels in the basal ganglia, occipital cortex, and brainstem. Specific therapy for mitochondrial disorders in children is not available. These patients are usually treated symptomatically with multivitamin therapy and other supportive treatment.

REFERENCES

- Kundu GK, Akhter A, Akhter S, Rhaman MM. Leigh syndrome: A rare mitochondrial disorder. Bangabandhu Sheikh Mujib Medical University Journal. 2016 Aug 18;9(2):126-8.
- Lake NJ, Bird MJ, Isohanni P, Paetau A. Leigh syndrome: neuropathology and pathogenesis. Journal of Neuropathology & Experimental Neurology. 2015 Jun 1;74(6):482-92.
- 3. Lopes T, Coelho M, Bordalo D, Bandeira A, Bandeira A, Vilarinho L, Fonseca P, Carvalho S, Martins C, Oliveira JG. Leigh syndrome: a case report with a mitochondrial DNA mutation. Revista Paulista de Pediatria. 2018(AHEAD).
- 4. Dinesh P, Raj MM, Gita S. Leigh syndrome: An unusual rare case report. IJSS. 2014;2:93-6.
- 5. GUPTA, Abhishek. Case Report: Leigh's Syndrome (Subacute Necrotising Encephalomyelopathy): A Case Report. International J. of Healthcare and Biomedical Research. 2016, 5(1): 8-12.
- Baertling F, Rodenburg RJ, Schaper J, Smeitink JA, Koopman WJ, Mayatepek E, Morava E, Distelmaier F. A guide to diagnosis and treatment of Leigh syndrome. J Neurol Neurosurg Psychiatry. 2014 Mar 1;85(3):257-65.