# **Scholars Journal of Medical Case Reports**

Abbreviated Key Title: Sch J Med Case Rep ISSN 2347-9507 (Print) | ISSN 2347-6559 (Online)

Journal homepage: https://saspublishers.com/journal/sjmcr/home

# Mediastinal Pancreatic Pseudocyst: A Case Report

Alaarabiou A\*, Lammat H, Rabbani K, Louzi A and Finech B

Department of Visceral Surgery, University Hospital Centres Mohammed VI, Marrakech, Morocco

**DOI:** 10.36347/SJMCR.2019.v07i09.011 | **Received:** 20.09.2019 | **Accepted:** 27.09.2019 | **Published:** 30.09.2019

\*Corresponding author: Alaarabiou Abdellatif

Abstract Case Report

Mediastinal pancreatic pseudocysts represent a rare complication of acute or chronic pancreatitis. A 68-year-old woman with a history of chronic pancreatitis was admitted with intermittent dyspnea, dysphagia and weight loss. Chest X-ray, computed tomography revealed a large paracardial pancreatic pseudocyst. These pseudocysts may lead to isolated thoracic symptoms. For accurate diagnostic and therapy planning, a multimodal imaging approach is necessary.

Keywords: Mediastinal paracardial.

Copyright @ 2019: This is an open-access article distributed under the terms of the Creative Commons Attribution license which permits unrestricted use, distribution, and reproduction in any medium for non-commercial use (NonCommercial, or CC-BY-NC) provided the original author and source are credited.

### INTRODUCTION

Pseudocyst formation is complication of chronic pancreatitis. Usually, these cysts are located inside and around the pancreas, and most often arise due to leakage of pancreatic secretions into surrounding tissues. In some cases the connection between the cyst and the pancreas is not evident on computed tomography (CT) or magnetic resonance imaging (MRI). Rarely, pancreatic pseudocysts can extend to the mediastinum [1, 2]. They may lead to pleural or pericardial effusion, cardiac compression due to mass effect and dysphagia [3, 4]. We report the case a patient with a history of chronic pancreatitis suffering from intermittent dyspnea and difficulties in swallowing solid foods. Imaging revealed large cystic lesions in the posterior mediastinum and upper abdomen. No symptoms of active pancreatitis were evident at initial admission.

# **CASE PRESENTATION**

68-year-old women had a history of chronic pancreatitis with intermittent acute exacerbations over the last 8 years. On admission, he described recurrent mild-tomoderate dyspnea after exercise and problems in swallowing solid food. He had lost 5 kg in weight during the last 2 months as a result. Clinical examination was inconclusive; laboratory investigations showed no sign of acute pancreatitis exacerbation. Serum lipase was within the normal range. On chest X-ray, a semitransparent intrathoracic mass adjacent to the heart (Figure 1).

The lung structure appeared normal. In view of the weight loss and with the differential diagnosis of neoplasm in mind, CT of the chest and upper abdomen was suggested. Contrast-enhanced CT was performed on a 16-slice scanner and revealed multiple cystic lesions extending from the pancreatic head and/or body to the upper abdomen and into the lower mediastinum. The size of the mediastinal cyst was  $10 \times 12 \times 14$  cm. It was shown by multiplanar reconstructions that all of the lesions were communicating.

The esophagus was partially surrounded by large cysts in the retrocardial and hiatal regions (Figure 2). The patient underwent surgery. Cysts received external drainage through an abdominal access. Analysis of the cystic fluid demonstrated high levels of amylase and lipase.

Follow-up CT after 15 days revealed nearly complete resolution of the pseudocysts. The external drainage was removed accordingly from the asymptomatic patient.

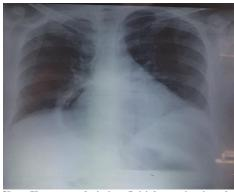

Fig-1: Chest X-ray on admission. Initial examination showed an intrathoracic mass overlying the right margin of the heart. No interstitial pulmonary edema was noted

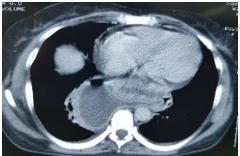

Fig-2: Contrast-enhanced computed tomography scan of the chest-abdomen. Paracardial cystic lesion

# **DISCUSSION**

Mediastinal pancreatic pseudocyst was first described in 1951 [5], and it remains a rare complication of pancreatitis. Chronic pancreatitis is responsible for the majority of cases in adults. Furthermore, post-traumatic occurrence has been described [6]. In general, pseudocysts appear in chronic pancreatitis in the absence of a recent attack of acute pancreatitis, but they may develop after an episode of an acute attack [2, 6-10]. Pathophysiologically, mediastinal pseudocysts develop after rupture of the pancreatic duct posteriorly into the retroperitoneal space. In most cases the pancreatic fluid enters the mediastinum through the esophageal or aortic hiatus [1, 8].

In the majority of reported cases, these cysts were diagnosed in symptomatic patients. Symptoms may include abdominal, chest and/or back pain, dyspnea, cardiac tamponade, dysphagia, odynophagia, cough and weight loss [2,4,6-8,11]. Most patients suffer from pain in the upper abdomen, which together with the patient's history and laboratory findings of pancreatitis, facilitate the correct diagnosis. Pleural effusion is present in the majority of mediastinal pseudocyst cases [2].

The presence of mediastinal pseudocysts in patients without pancreas-related signs and symptoms (pain, serumenzyme elevation) is unusual. In our case, the patient complained of intermittent dyspnea and dysphagia. He could not definitely connect the

symptoms with specific physical activities. For diagnosis, CT scans are superior to ultrasound in detecting mediastinal masses. Sometimes chest X-ray can reveal a space-occupying mass in the posterior or middle mediastinum. Newer techniques such as endoscopic ultrasound have been reported to be extremely useful, particularly when a guided fine needle aspiration is also performed [12].

The initial X-ray in our case showed a semitransparent intrathoracic mass in the lower mediastinum, leading to the differential diagnoses of lipoma, fat-containing hernia, or cystic tumor. CT scans showed a cystic lesion, and the finding of communicating cystic structures in the upper abdomen confirmed the diagnosis of pancreatic pseudocysts. Primary therapeutic options include surgery with internal or external drainage of the pseudocysts (cystogastrotomy and cystoenterostomy), percutaneous, transpapillary, transgastric and transesophageal endoscopic drainage [1, 2, 5, 6, 9]. Transhiatal drainage of mediastinal pseudocysts has been described [10]. Cases with successful medical therapy using somatostatin analog and bromhexine hydrochloride have been published [7, 13, 14]. A surgical approach was favored in our patient.

In view of the results of laparotomy and histology, it could be suspected that postinflammatory changes led tostricture of the pancreatic duct, stenosis and subsequent rupture of the duct into the retroperitoneal space, where over time, the pseudocysts developed and extended through the esophageal hiatus. The communication of the mediastinum and abdominal parts may explain the intermittent nature of the patient's symptoms: levels of cardiac impairment and pressure on the esophagus depend on the intra-abdominal pressure, which causes a shift of fluid into the mediastinal part of the pseudocyst. Since no malignant neoplasm could be found, it is probable that the weight loss of the patient was due to the difficulties in swallowing.

A multimodal approach of multislice CT with multiplanar reformations and three-dimensional MRCP proved to be necessary for the accurate assessment of pancreatitis complication and were important for intervention planning [17]. Nonetheless, a substantial drawback in this case was that the suspected pancreatic neoplasm could not be ruled out by diagnostic imaging.

### **CONCLUSION**

Mediastinal pseudocysts are a rare complication of pancreatitis. They may appear in the setting of acute exacerbation of an underlying chronic pancreatitis, but more often present with unspecific symptoms including dyspnea and dysphagia. Our case has illustrated that pseudocysts should be considered as a differential diagnosis in the evaluation of mediastinal masses in a patient with a history of pancreatitis. For

accurate diagnosis and therapy planning, a multimodal imaging approach is necessary.

#### **Abbreviations**

CT: computed tomography; MRCP: magnetic resonance cholangiopancreatography; MRI: magnetic resonance imaging.

# **Competing interests**

The authors declare that they have no competing interests.

# **REFERENCES**

- 1. Johnson RH Jr, Owensby LC, Vargas GM, Garcia-Rinaldi R: Pancreatic pseudocyst of the mediastinum. Ann Thorac Surg. 1986,41:210-212.
- Rose EA, Haider M, Yang SK, Telmos AJ: Mediastinal extension of a pancreatic pseudocyst. Am J Gastroenterol. 2000, 95:3638-3639.
- 3. Casson AG, Inculet R: Pancreatic pseudocyst: an uncommon mediastinal mass. Chest. 1990, 98:717-718.
- 4. Chettupuzha AP, Harikumar R, Kumar SK, Thomas V, Devi SR: Pancreatic pseudocyst presenting as odynophagia. Indian J Gastroenterol. 2004, 23:27-28.
- 5. Topa L, Laszlo F, Sahin P, Pozsar J: Endoscopic transgastric drainage of a pancreatic pseudocyst with mediastinal and cervical extensions. Gastrointest Endosc. 2006, 64:460-463.
- Komtong S, Chanatrirattanapan R, Kongkam P, Rerknimitr R, Kullavanijaya P: Mediastinal pseudocyst with pericardial effusion and dysphagia treated by endoscopic drainage. JOP. 2006, 7:405-410.
- Tsujimoto T, Takano M, Tsuruzono T, Hoppo K, Matsumura Y, Yamao J, Kuriyama S, Fukui H: Mediastinal pancreatic pseudocyst caused by obstruction of the pancreatic duct was eliminated by bromhexine hydrochloride. Intern Med. 2004, 43:1034-1038.

- Bhasin DK, Rana SS, Chandail VS, Nanda M, Sinha SK, Nagi B: Successful resolution of a mediastinal pseudocyst and pancreatic pleural effusion by endoscopic nasopancreatic drainage. JOP. 2005, 6:359-364.
- Bardia A, Stoikes N, Wilkinson NW: Mediastinal pancreatic pseudocyst with acute airway obstruction. J Gastrointest Surg. 2006, 10:146-150.
- 10. Sadat U, Jah A, Huguet E. Mediastinal extension of a complicated pancreatic pseudocyst; a case report and literature review. J Med Case Reports. 2007, 1:12.
- 11. Suga H, Tsuruta O, Okabe Y, Saitoh F, Noda T, Yoshida H, Ono N, Kinoshita H, Toyonaga A, Sata M: A case of mediastinal pancreatic pseudocyst successfully treated with somatostatin analogue. Kurume Med J. 2005, 52:161-164.
- 12. Groeneveld JH, Tjong A, Lieng JG, de Meijer PH: Resolution of a complex mediastinal pseudocyst in a patient with alcoholrelated chronic pancreatitis following abstinence from alcohol. Eur J Gastroenterol Hepatol. 2006, 18:111-113.
- 13. Saftoiu A, Ciurea T, Dumitrescu D, Stoica Z. Endoscopic ultrasound- guided transesophageal drainage of a mediastinal pancreatic pseudocyst. Endoscopy. 2006, 38:538-539.
- 14. Baron TH, Wiersema MJ: EUS-guided transesophageal pancreatic pseudocyst drainage. Gastrointest Endosc. 2000, 52:545-549.
- 15. Geier A, Lammert F, Gartung C, Nguyen HN, Wildberger JE, Matem S: Magnetic resonance imaging and magnetic resonance cholangiopancreaticography for diagnosis and preinterventional evaluation of a fluid thoracic mass. Eur J Gastroenterol Hepatol. 2003, 15:429-431.
- Mohl W, Moser C, Kramann B, Zeuzem S, Stallmach A: Endoscopic transhiatal drainage of a mediastinal pancreatic pseudocyst. Endoscopy. 2004, 36:467.
- 17. Ingram M, Arregui ME: Endoscopic ultrasonography. Surg Clin North Am. 2004, 84:1035-1059.